





"Injuries and occurrences in the quality of carcasses related to poultry of high genetic performance and possible solutions"

vitor.hugo@cobb-vantress.com

Evolution of the percentage of partial condemnation in Brazil in heads (Since 2012 until June 2019)

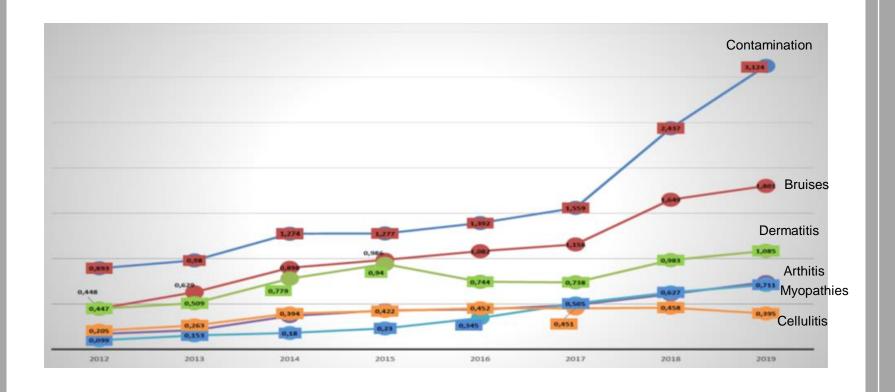

Source: Dipoa = SIGSIF

Evolution of the percentage of condemnation in Brazil in heads (Since 2012 until June 2019)

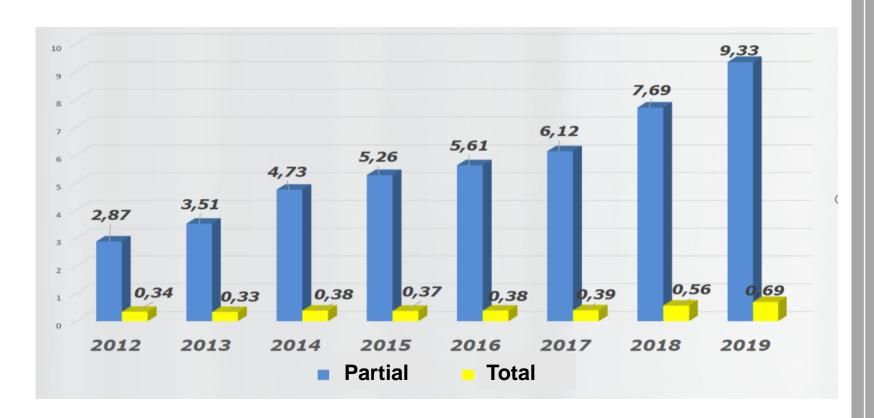

Source: Dipoa = SIGSIF

In the first half of 2019, WOG Yield was affected, reducing by approximately 1%!!

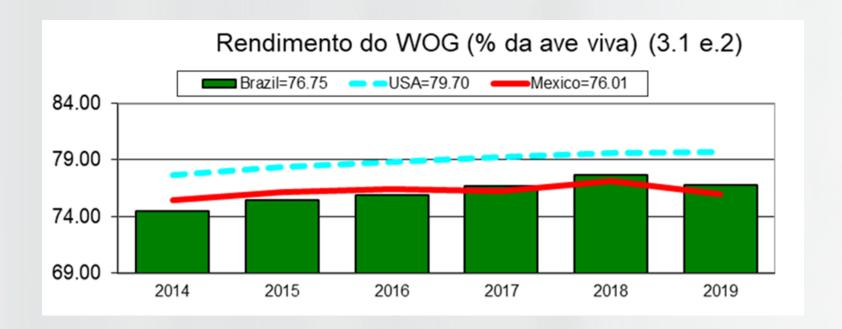



Breast Yield - Even with the highest condemnation, increased 0.3%!!

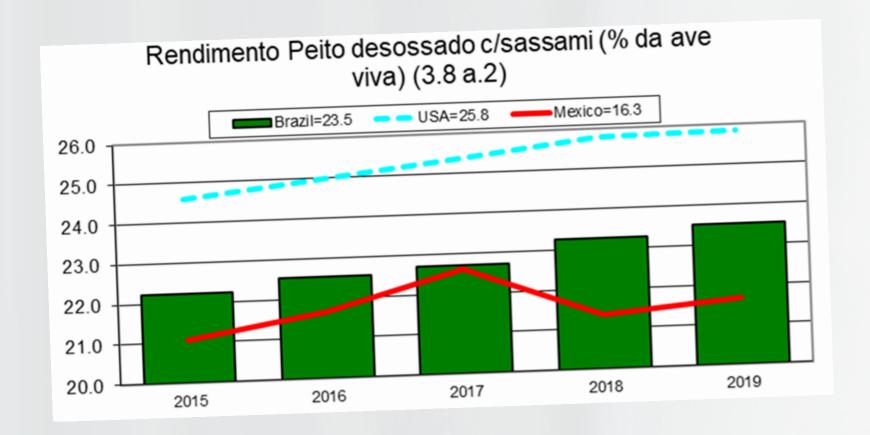



Myopathies

Myopathies are muscle alterations that don't allow the muscles to work properly, which results in muscular weakness and damages to the carcasses!

Rutz (2017)



Muscle Myopathies

- Green Muscle Disease
- Back Myopathy
- White Striping
- Spaghetti Breast
- Breast Hemorrhages
- Wood Breast
- Feathered Tenders
- Impact of Downgrades



Deep Pectoral Myopathy

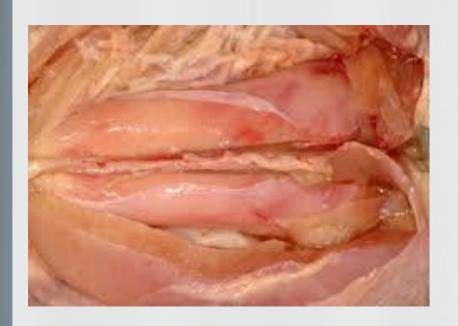

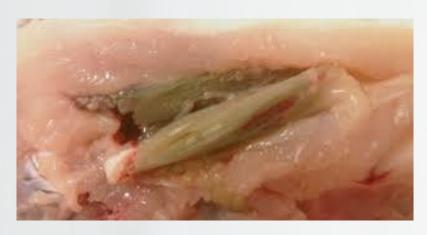

According to Bailey et al, 2015, one of the first myopathies ever registered was the DPM. Initially, it was seen in turkeys (1975) and then in broilers (Richardson et al., 1980).

Deep Pectoral Myopathy

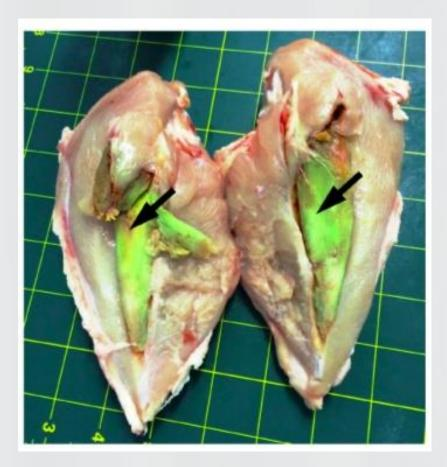

Incidence: 1% (Bianchi et al., 2006)

Bailey et al (2015)

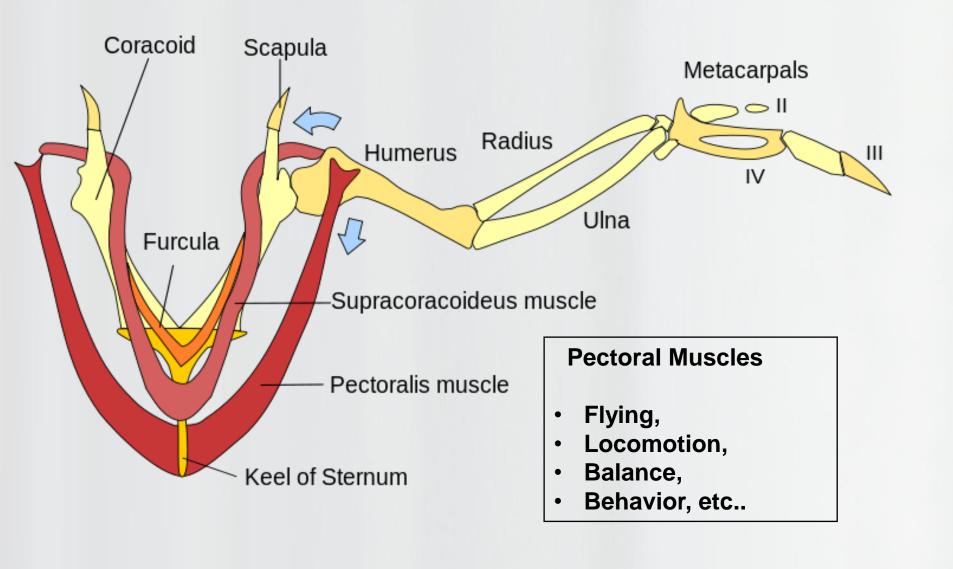

The flight muscles of the birds Source: Sezny Gall. 2019

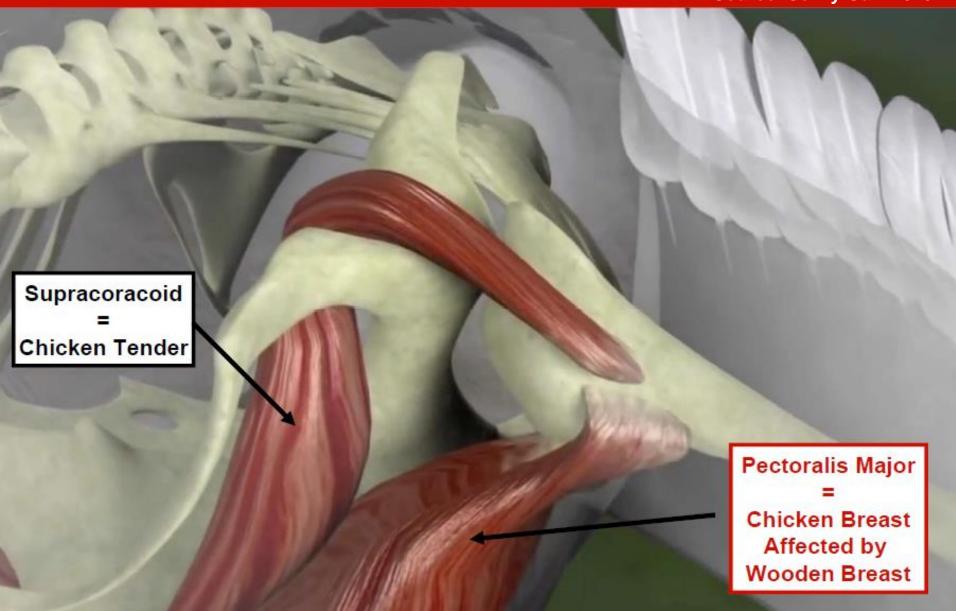

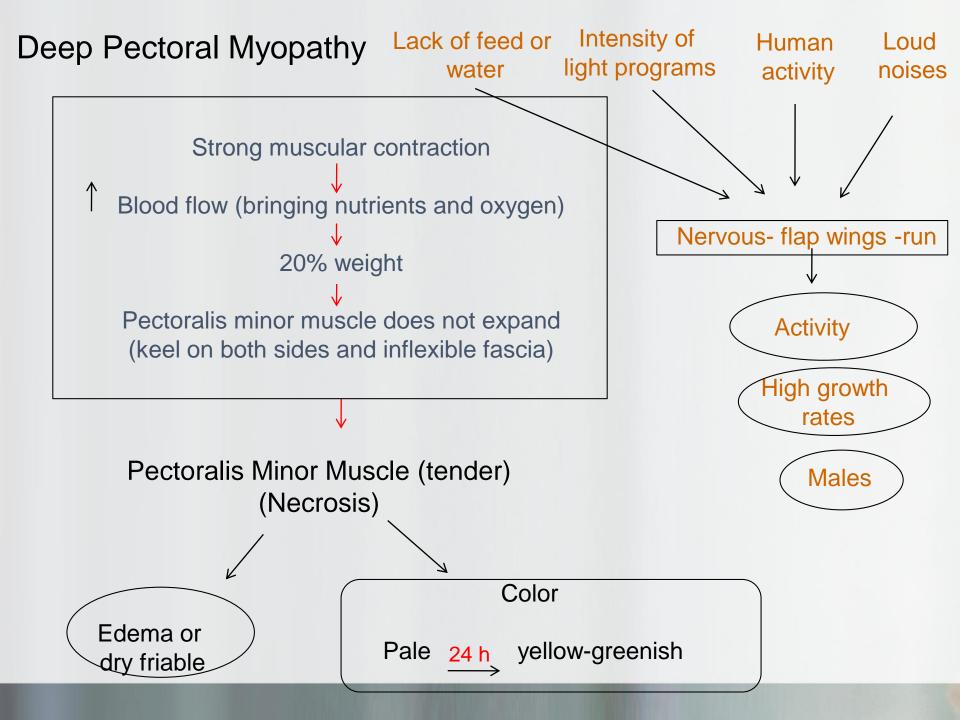

Deep Pectoral Myopathy: A Penalty of Successful Selection for Muscle Growth

WALTER G. SILLER

Agricultural and Food Research Council, Poultry Research Centre, Roslin, Midlothian EH24 9PS, Scotland

(Received for publication November 7, 1984)

ABSTRACT Deep pectoral myopathy (DPM) is a disease that affects commercial poultry selected for large breast muscle development. The muscle affected by the disease is the supracoracoid muscle and usually one side of the breast musculature atrophies. The necrotic muscle has a charac-

Pathological changes can be detected within 15 minutes when broilers are induced to flap their wings for short periods of time. Myofiber degeneration sets in within an hour.

(Wilson, 1990)

Deep Pectoral Myopathy: a well known compartment syndrome in broilers and turkeys (asymmetrical)

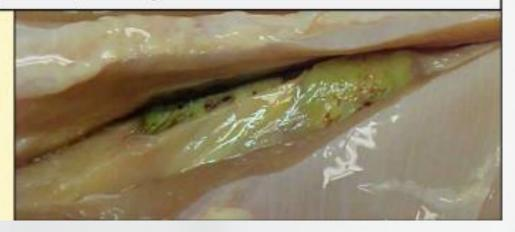

Back Myopathy

- Back myopathy management relate (flapping)
 - Seasonal effect? Some times more in summer

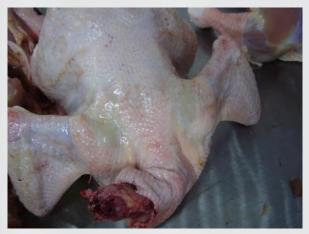

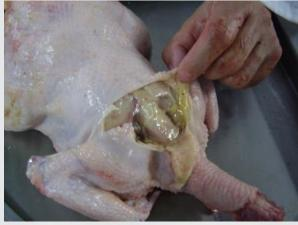

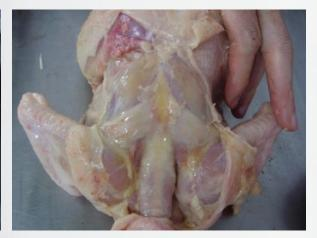

The Customer Determines the Future

- Public: Voting with their ballot and their store purchase.
- Retailers: Choices in suppliers / products.

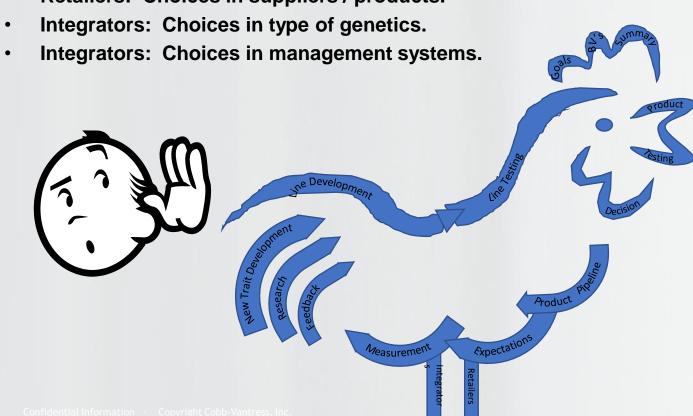

Cooper, 2019





Market Feedback

Cooper, 2019

Brazil Labor Costs: > 10% per Year

Síntese

Ano de 2019



- No custo industrial, os itens mais relevantes são: mão de obra, embalagem, energia e custo dos investimentos.
 - Mão de obra: Enquanto o custo de mão de obra no Brasil aumentou 127% em dólares de 2006 a 2018, nos principais países competidores o aumento foi muito mais baixo, de 31% nos Estados Unidos, 23% na Tailândia e 15% na Europa. A desvalorização cambial em 2015, não foi suficiente para compensar os elevados aumentos salarias ocorridos nos últimos 12 anos.

Market Trends

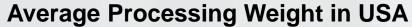

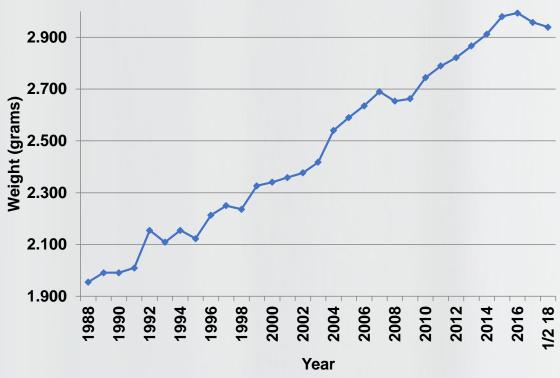



Market Trends & Legislation

Hot Off The Press

www.Bloomberg.com (February 28, 2019)

Markets

Weight in USA

Average Processing

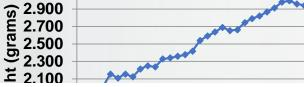

Big Birds Are So 2017. The Money Is Now in Smaller, Tender Chicken

Only 2 large primary breeding companies left





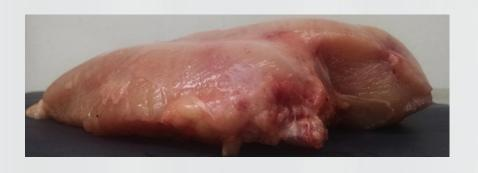

Wooden Breast (WB)



White Striping (WS)

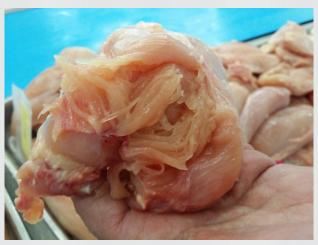

Spaghetti Breast (SM)



• The onset and severity of each anomaly are influenced by the same factors: Genotype (High > Standard Breast Yield) (Petracci et al., 2013^a; Alnahhas et al., 2016), Gender (Males > Females) (Lorenzi et al., 2014), Growth Rate (Fast > Slow) (Kuttappan et al., 2012b), Diet (High > Low Energy) (Cruz et al., 2016), and *P. major* Weight (Heavy > Light) (Petracci et al., 2014; Mutryn et al., 2015; Chatterjee et al., 2016).

J.R. Griffin et al, 2017



What is the incidence of these myopathies?

- Incidence of Moderate and Severe WB in commercial US plants, 2016 (Casey Owens, UofA)
- 5 10% in 7 lb (3.17 Kg) broiler.
- 20 25% in 8.5 +lb (> 3.86 Kg) broiler.



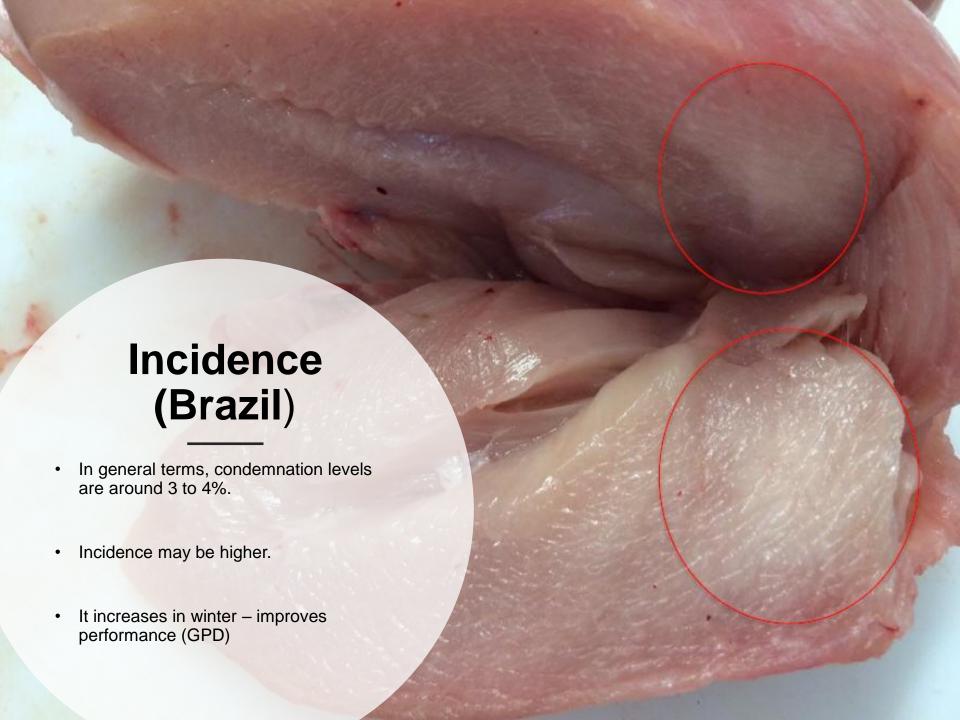

Relation of Breast Myopathies (Total x Partial) with Daily Weight Gain (Condemnation)

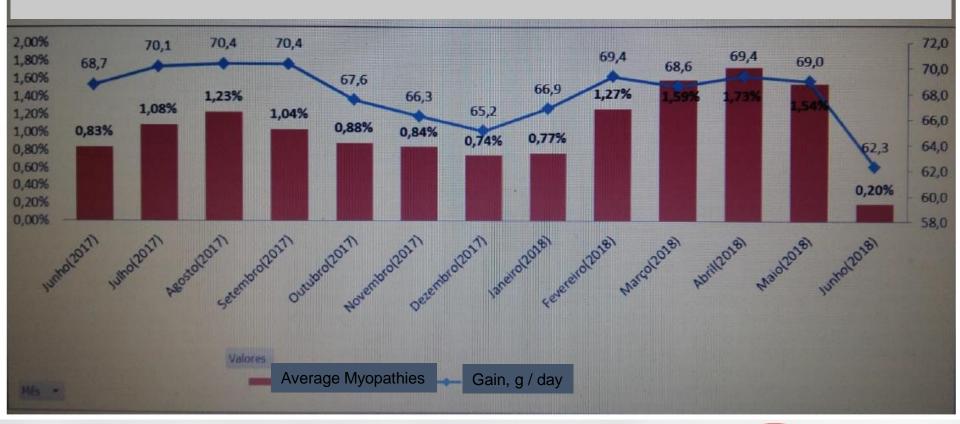



1) WS

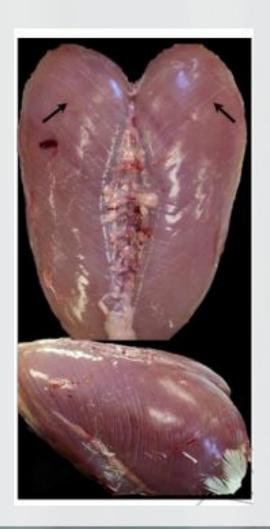

Starting with the onset of WS on day 16.



J.R. Griffin et al, 2017



2) Petechial Epimysium Hemorrhages

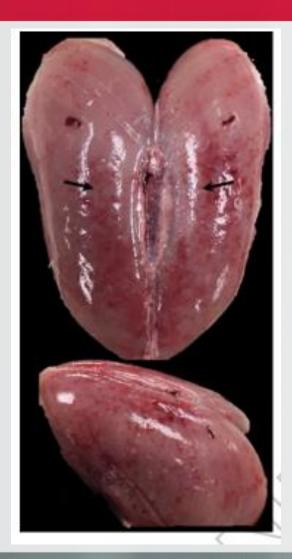

On day 18, was the initial onset of SM and surface (epimysium) petechial hemorrhages.

J.R. Griffin et al, 2017



3) Intramuscular hemorrhages

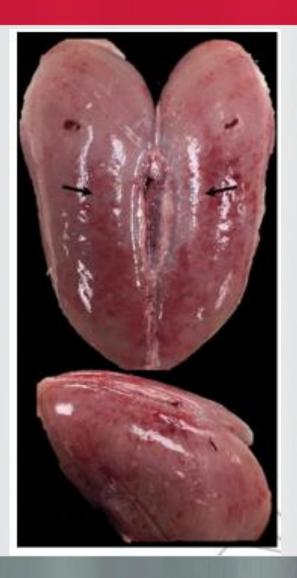

(Deep intramuscularHemorrhaging (bruising) on day 21.

J.R. Griffin et al, 2017



4) Ischemia (WB)

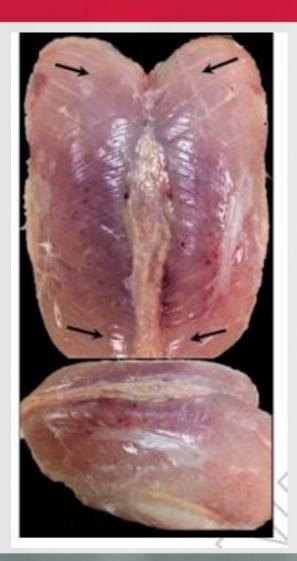

Occurred on day 23 and was characterized as a P. major muscle that was extremely pale in color with a ridge-like bulge on the caudal end. More severe cases of WB were observed beginning on day 30 and this include prominent changes in muscle. Shape (firm and flat with a prominent ridge on the caudal end), interstitial viscous fluid acumulation, and hemorrhaging (surface and intramuscular). In the most severe cases, affected muscles were completely void of any vascularization throughout the entire P. major muscle with a thick, viscous yellow interstitial exudate surrounding the muscle.



Spaghetti Breast (SM)

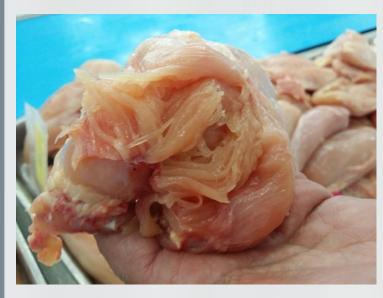

J.R. Griffin et al, 2017

Lastly, a more recent muscular abnormality to be reported in the P. major of modern broilers, has been termed Spaghetti Meat (SM), myopathy due to altered structural integrity of the P. major, caracterized by poor fiber uniformity (Baldi et al., 2017). SM has been previously shown to be associated with WS (Baldi et al., 2017). The initial onset of SM ocurred after (day 18) the initial onset of WS (day 16) and coincided with the initial onset of epimysim hemorrhages. The ocurrence of SM myopathy is variable among birds and often difficult to detect visually in the photographs.

Immature intramuscular connective tissue

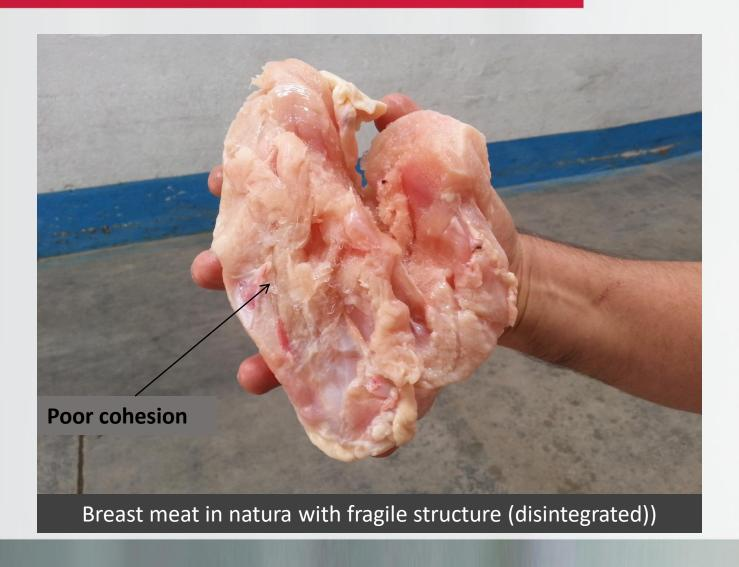

"Spaghetti" Meat

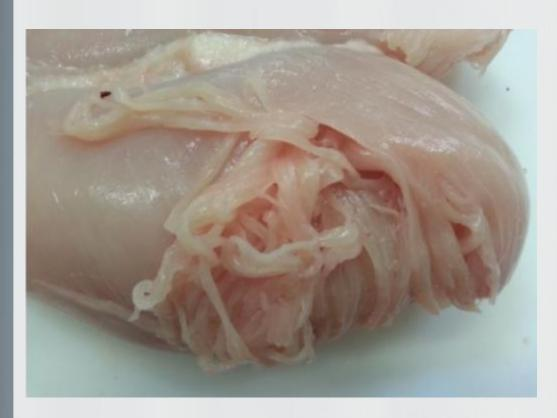

Macroscopically:

Pectoralis major, extremely soft and friable when palpated after chilling.

Other characteristics:

Because of impaired appearance, poultry plants tend to downgrade it and potentially divert the meat into processed products with high economical losses

Affects typically females Growth related myopathy

Source: Auburn University - Sarge Bilgili; University of Arkansas - Owens, 2016



What is Wooden Breast?

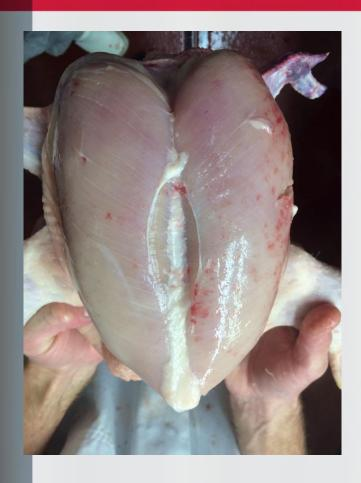

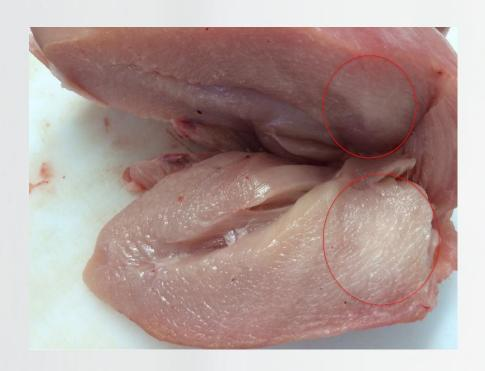

Ischemic Aseptic Necrosis!

(Bilgili, 2016)

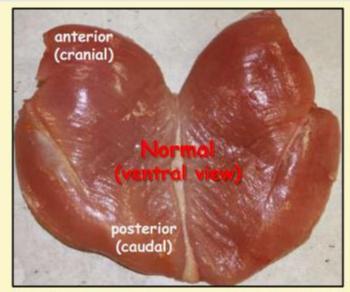

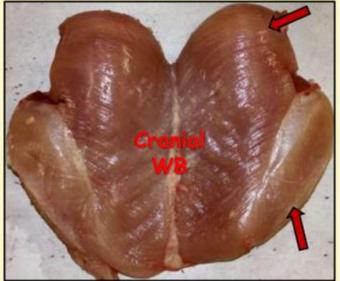

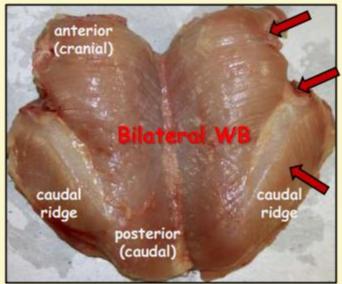

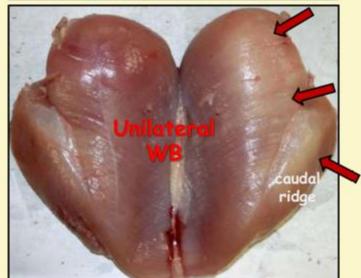

Microvascular Limitations of the Pectoralis major

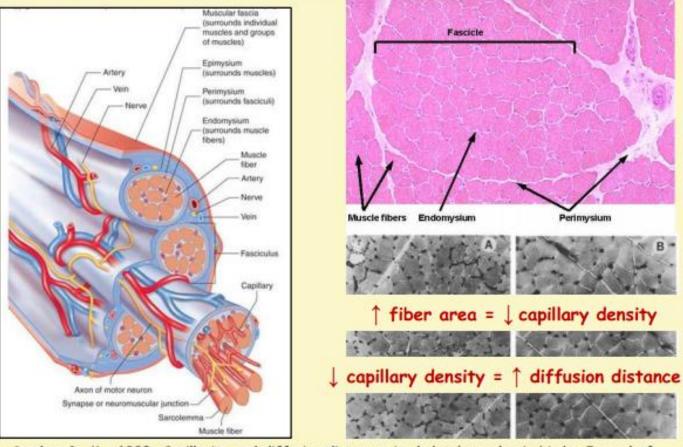

Snyder, D. K., 1990. Capillarity and diffusion distances in skeletal muscles in birds. Journal of Comparative Physiology B 160:583-591.



Dorsal-to-Ventral Flow of Arterial Blood

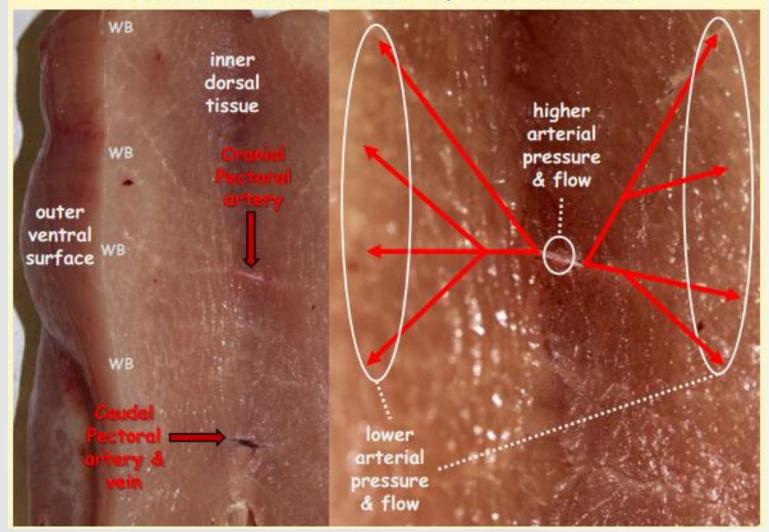



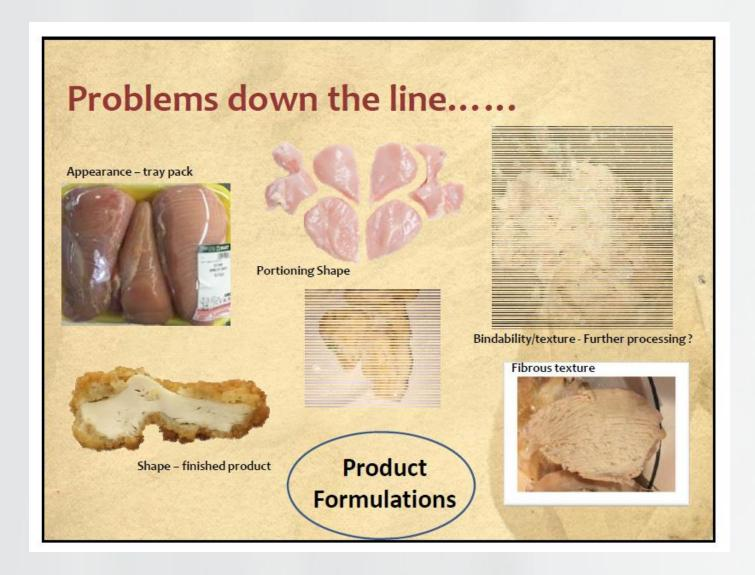



SCORING SYSTEM FOR THE NUTRITION RESEARCH

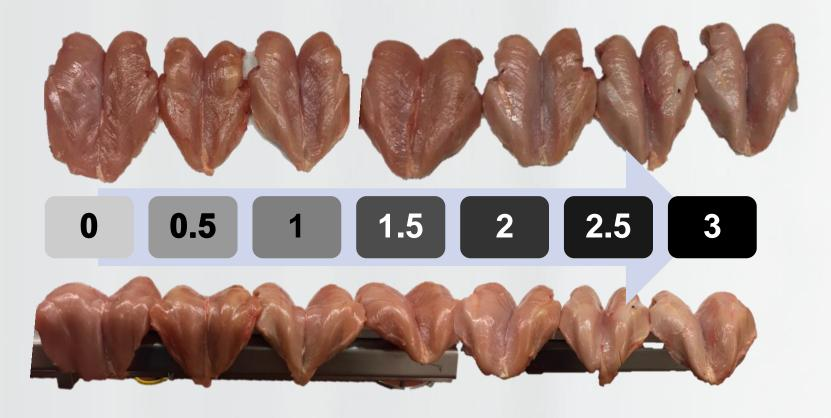

Courtesy: Casey Owens - University of Arkansas, USA



Tender Grading*

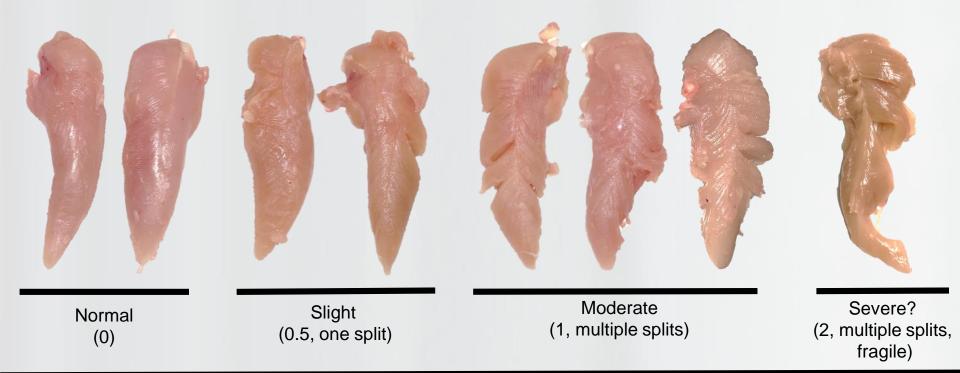

*grades for feathering/"gaping"

A. R. Jackson and C.M. Owens

Tender Grading*

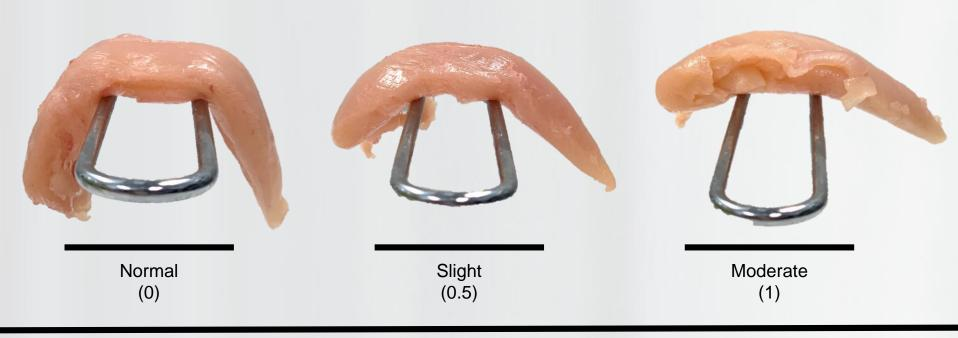

*Woody characteristics

A. R. Jackson and C.M. Owens

Cooper, 2019



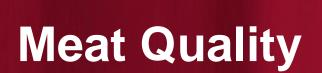

Cooper, 2019

Cobb focus to eliminate WB

- ➤ Hard goals to improve our pedigree and pipeline birds for meat quality (2014 onwards).
- Employ a combination of invasive (during dissection) and non-invasive (during field selection) to detect wooden breast and eliminate birds.
- Selectors trained on a repeatable scoring system to palpate breast meat on live birds and score for normal, hard and woody breast.
- Family information used and high incidence families are completely eliminated.
- Meanwhile: We have been working with researchers on 3 continents to identify management solutions, identify new technologies or selection techniques, or to identify causes of Wood Breast.



Dissection Practices

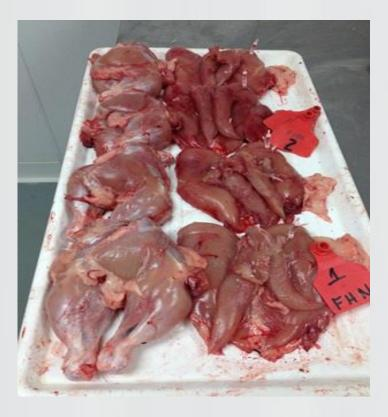





Imaging Systems

Siewerdt, 2019

- X-rays
- Ultrasound
- CT scanners



Requirements

- Throughput
- Safety
- Precision



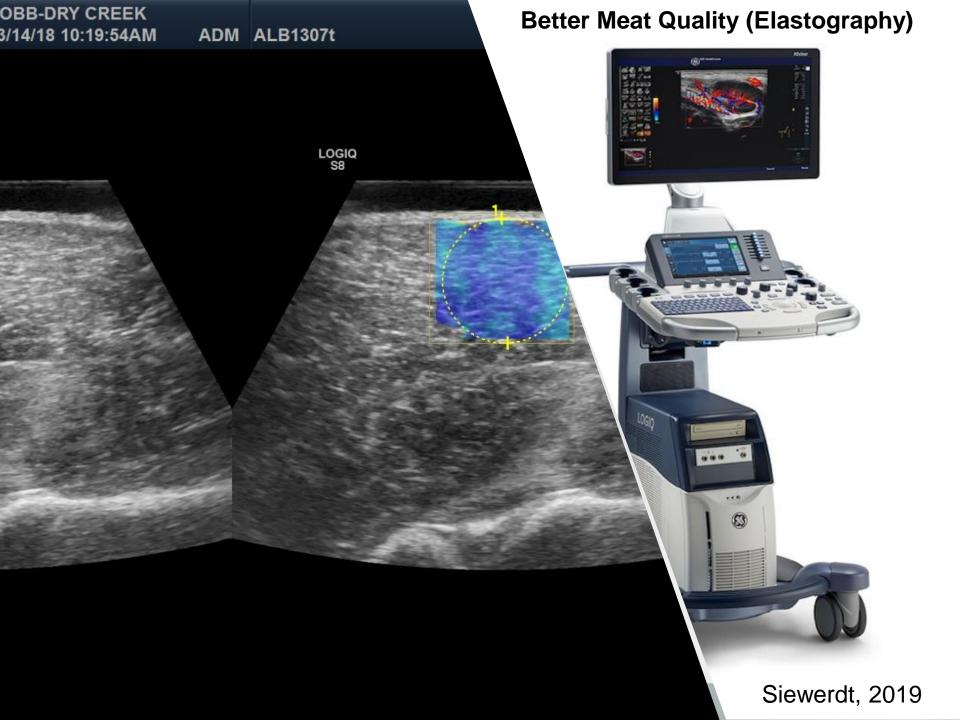

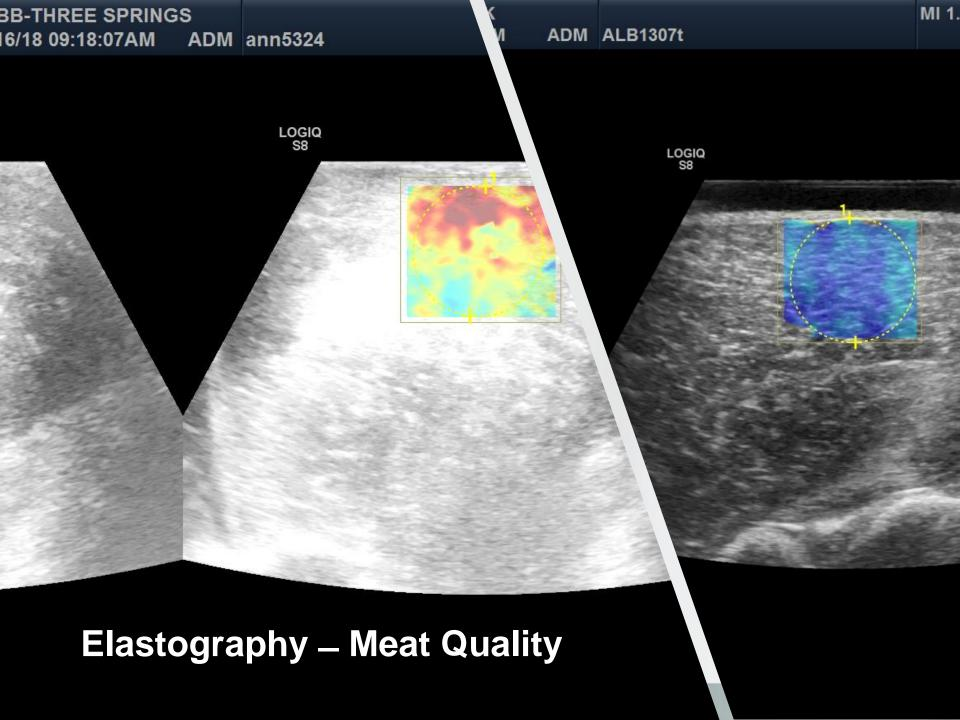

Cobb's Woodyrator®



Percent Wood Breast

by Breed & Company

Comparison between the 2 available breeds in each complex.

Breed	Company A	Company B	Company C	
Cobb 500 ™	14.6%	3.4%	0.9%	
Competitor (High Y)	37.7%	8.9%	7.2%	
Avg. Weight	4.01Kg (8.85lb)	3.47Kg (7.64lb)	2.67Kg (5.88lb)	

Company A: both breeds were from the same grower

500 fillets per breed per comparison



Scoring Wooden Breast

Degree 0



Degree 3



Degree 1



Degree 4

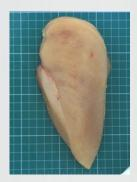

Degree 2



Source: Universidade Federal Do Rio Grande Do Brazil



FROM: Livia Pegoraro

DATE: August 28, 2019

SUBJECT: Summary of CVB Pen Broiler Trial BZ 061919

PURPOSE

To compare broiler performance between MVxC500S and Competitor 3razil Ipigua Research Farm, House 1. The objective is look for results at "griller" bird (1.5 kg to Middle East) and "broiler" (3.4 kg).



Table 9. Yield results by treatment in Males with 7 weeks of age.

Treatment	Yield Age	% Fillet	% Breast	Score WB*	% Wing
MVxC500S	50d	21.86%	26.67% a	3.06 b	7.76% a
Competitor	48d	21.46%	25.68% b	3.45 a	7.38% b

^{*} Score WB = Mean of the Wooden Breast score in each treatment. The results range from 0 to 4 where 0 is absence and 4 is the most severe score.



4 lbs: 2017 Cobb700 vs Cobb500









4 lbs: 2017 Cobb500 vs 1956 broiler

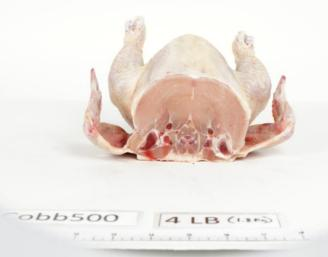





Cooper, 2019



48d (4)



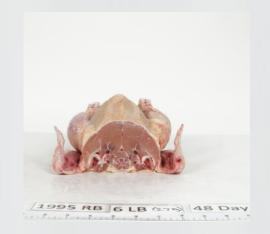





Production Pyramid

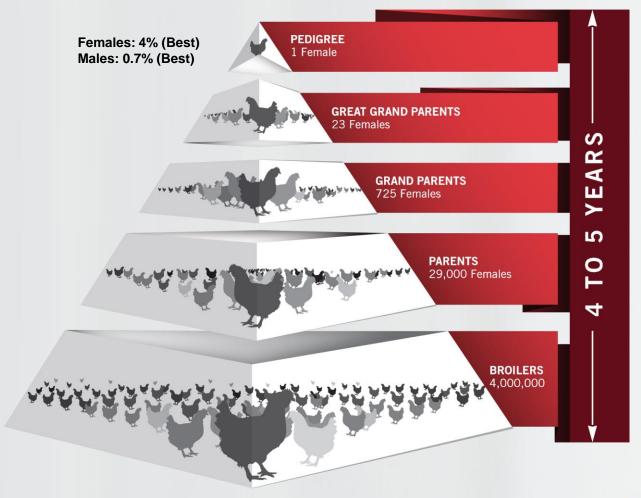



Balanced Selection of Breeding Stock





Balanced Selection of Breeding Stock

- We actually sacrifice breast meat yield progress to make sure that we keep steady pressure on the improvements in meat quality!!!
- HOWEVER If we fall too far behind our competition on breast meat yield, we will be out of business if the customer is not willing to pay for better quality meat.

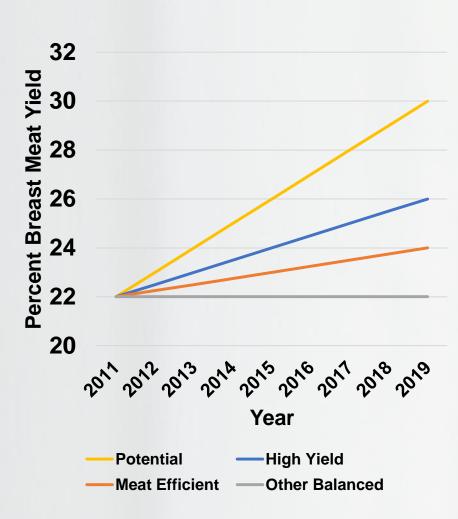

Confidential Information - Converget Cobb-Vantress Inc

Changes in Breast Meat Yield by Weight Class

The change in breast meat yield in Agri Stats Large Bird Debone category has increased at an average rate of 0.55% per year since 1997

(0.41%/year for the last 5 years).

The change in breast meat yield in Agri Stats Tray Pack category has increased at an average rate of 0.44% per year since 1997

(0.39%/year for the last 5 years).

 The change in breast meat yield in Agri Stats Fast Food category has increased at an average rate of 0.33% per year since 1997

(0.27%/year for the last 5 years).



WB reduction compared to initial incidence!!

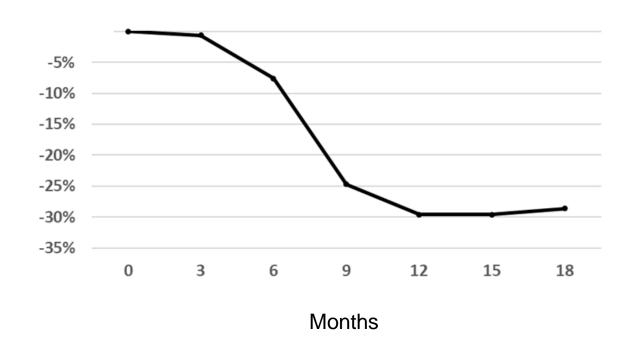

Chicken Choices that affect Chick-fil-A

- How Big
 Bigger is Cheaper, but also affects probability of WB
- High Yield versus Meat Efficient

Remember

- At the same weight, every year the birds have thicker breast fillets
- The thickness increases faster at heavier weights & in HY breeds



Woody Breast (WB) – Research Highlights

Growthout - Possible solutions:

- ➤ Higher levels of Lysine, increases the condition, but there is also increased gain and yield (Cobb Brazil, 2016)
- ➤ Broilers raised with Meat and Bone meal, Feather Meal and Poultry Byproduct meal diets have less incidence of WB (Cobb Brazil, 2017).
- Higher Glycine during 1-14 days doesn't reduce the condition (Cobb US, 2017).
- Reducing 15% of Protein/Amino acids during 12-24d, partially reduced WB score 3 at 45d without compromising BW gain, FCR, and yield (Jason Lee, ANC 2016).
- ➤ Reducing 10% of Protein/Amino acids during 11-21d, partially reduced WB score 3 at 42d without compromising BW gain, FCR, and yield in males broilers (Cobb Brazil, 2017).
- Activity didn't affect WB occurrence (ongoing study, UofA)

Woody Breast (WB) – Research Highlights

Growthout - Possible solutions:

- Nutrients associated with oxidative stress:
 - Vitamin C, Vitamin E, Se (inconsistent results)
 - Minerals: Zn, Se, Cu, Mn. (Sirri et al, 2016) found not effect between normal and WB fillets.
 - + Super dose phytase due to release of trace minerals?

All together as a premix has partially reduced WB, but it didn't disappear it (York, 2017)

PARECER: Com base no exposto, as miopatias de peito de frango White striping e Woode breast não apresentam risco a saúde pública. Os peitos de frango acometidos com lesões restritas, sendo legislação vigente, devem ser retiradas apenas as lesões e somente os peitos caracterizados como lesões extensas, com graus de severidade 4, nos quais apresentam alterações organolépticas que comprometem o aspecto ("repugnante") do corte/carcaça, devem ser condenados.

Autor: Docente da Instituição de pesquisa: Liris Kindlein, Professora Associado IV, Departamento de Medicina Veterinária Preventiva. Faculdade de Veterinária. UFRGS, CRMV-RS 6760.



PARECER TÉCNICO DO PONTO DE VISTA SANITÁRIO SOBRE PEITOS DE FRANGO DE CORTE ACOMETIDOS COM MIOPATIA WOODEN BREAST - AMADEIRADO

MIOPATIA WOODEN BREAST – AMADEIRADO (BREVE REVISÃO)



Any questions?

